## Pedigree For COUNTRY N TALAKIRIDGE SHELBY



Breed: Australian Labradoodle

Color:

Sex: Female

Born: 01/21/2018

Reg. #: AVID 844867296

Bred by: Country Labradoodles

	0	wned by:			
Parents	Grand-Parents	Great-Grand-Parents	Great-Great-Grand-Parents		
		Sunsethills Tempt N Charm,	Sunsethills Prince Charming,  Australian Labradoodle Golden-Cream ALF;		
	Country Totally Charming,	Australian Labradoodle Chocolate Fleece	Tassies Chocolate Temptation,		
	025801100	Australian Labradoodie Chocolate Fleece	Australian Labradoodle Chccolate Wool ALF4		
	Australian Labradoodle Cream &		aAprina's Elussive Legend,		
	White Parti Wavy Fleec	Country Perfect Silhouette,	Australian Labradoodle Apricot Light Red Fleece		
Country Premium Cuppa	8	Australian Labradoodle Cream Curly Fleece	Country Redd Russett,		
Joe, 840573615			Australian Labradoodle Apricot Fleece		
Australian Labradoodle Chocolate		Dutlanda Dahu Jagu DI 570	Tegan Park Cool Dude,		
		Rutlands Baby Joey, RL579	Australian Labradoodle Chocolate Wool		
	Country Cocoa Or Cuppa	Australian Labradoodle Chocolate Fleece	Rutlands Kizmet,		
	Joe, Australian Labradoodle Parchment		Australian Labradoodle Cafe, Fleece		
	Australian Labradoodie Parchinent	Country Midnight Jade,	Sierra Vista's Triton,		
		Country Midnight Sade,	Australian Labradoodle Cream Fleece		
		Australian Labradoodle Black	Country Lil Black Beauty,		
			Australian Labradoodle Black		
		Tegan Park Firestone,	Rutlands Copper Art,		
		regairr aix rifestorie,	Australian Labradoodle Apricot Wool		
	Tegan Park Neptune,	Australian Labradoodle	Tegan Park Cocomo,		
	Australian Labradoodle Cream Fleece		Australian Labradoodle Cafe		
	Australian Eabradoodie Orean Fieedo	Tegan Park Ariel,	Tegan Park Quick Silver,		
		regair air Anei,	Australian Labradoodle Silver		
Country Image of Neptune,		Australian Labradoodle Cream fleece hair	Tegan Park Rapp,		
Avertaglian Laborata adla Oballi Wasa Flagora			F1		
Australian Labradoodle Chalk Wavy Fleece		Tonnogoo Dealar Ten	US Labradoodles Dakota,		
		Tennessee Rocky Top,	Australian Labradoodle Caramel Fleece		
	Heartlands Ruby Redd Lucy,	Australian Labradoodle Red Curly Fleece	Redd Jewel Ruby,		
	Australian Labradoodle RED		Australian Labradoodle Red Wool		
A	, tustialian Easiadoodio NES	Lakefront Ruby,	Tegan Park Firestone,		
	,	Australian Labrada alla Amiast Flanca	Australian Labradoodle		
		Australian Labradoodle Apricot Fleece	Tegan Park Aaliyah of Lakefront,		
			Australian Labradoodle Cream/gold Fleece		
			,*		

# **Orthopedic Foundation for Animals Preliminary (Consultation) Report**



Email: ofa@offa.org

Website: https://www.ofa.org

SHELBY NOREG1992645 registration number registered name F HYBRID breed sex 7/30/2017 A Not-For-Profit date of birth Organization 844867296 age at evaluation in months tattoo/microchip/DNA profile 2/14/2019 1992645 date of report application number film/case no(s) VETERINARY MEDICAL CENTER **ELIZABETH FERRIS** Veterinariar 8165 MORRO RD CYNTHIA WILLIAMS STE A-D 2120 PRESIDIO WAY ATASCADERO, CA 93422 SAN MIGUEL, CA 93451 RADIOGRAPHIC EVALUATION OF PELVIC PHENOTYPE WITH RESPECT TO HIP DYSPLASIA The study must be repeated when the animal is 24 months of age or older to qualify for an OFA number. BORDERLINE HIP JOINT CONFORMATION **EXCELLENT HIP JOINT CONFORMATION\*** superior hip joint conformation as compared with other marginal hip joint conformation of indeterminate status with respect to hip dysplasia at this time - Repeat study in six individuals of the same breed and age MILD HIP DYSPLASIA GOOD HIP JOINT CONFORMATION\* radiographic evidence of minor dysplastic changes of the hip well formed hip joint conformation as compared with other joints individuals of the same breed and age MODERATE HIP DYSPLASIA FAIR HIP JOINT CONFORMATION\* minor irregularities of the hip joint conformation as compared well defined radiographic evidence of dysplastic changes of the hip joints with other individuals of the same breed and age SEVERE HIP DYSPLASIA radiographic evidence of marked dysplastic changes of the hip joints **ELBOW JOINTS - FLEXED LATERAL VIEW** HIP JOINTS - STANDARD VD VIEW RADIOGRAPHIC FINDINGS negative for elbow dysplasia 🔍 subluxation remodeling of femoral head/neck **ELBOW DYSPLASIA** osteoarthritis/degenerative joint disease Grade I shallow acetabula Grade II acetabular rim/edge change unilateral pathology left right Grade III transitional vertebra RADIOGRAPHIC FINDINGS spondylosis panosteitis degenerative joint disease (DJD) other ununited anconeal process (UAP)

fragmented coronoid process (FCP)

osteochondrosis

Tele: (573) 442-0418

Fax: (573) 875-5073

G.G. KELLER/DVM, MS, DACVR CHIEF OF VETERINARY SERVICES

Consultation by:



**Orthopedic Foundation for Animals** 2300 E Nifong Blvd, Columbia, MO 65201-3806 Phone: (573) 442-0418; Fax: (573)875-5073 www.offa.org, A not-for-profit organization

**Companion Animal Eye Registry (CAER)** 

	ant. o	chamb	ber						<u>_</u> و				) Z	ATARACT		iris iris iris	shee to co to le to lr	ets orne ens	ea		□ fr □ si □ m	ngle	9	ing			/// P	· ·		$\int_{\mathbb{Z}}$	ORNEA	7						٠
														Incomp.																							RIGI	
														Incip.	pei.							Pig	2.		dys		р	5		<u> </u>					S	_	RIGHT EYE	
	per			NS	Su	reso	ge							Punc.	olone.		р	iris					nent	dysti	trop		asm	rtila		erfc						erat	1500/100	
de	siste	P	<	blux	spec	orbir	nera			post	ante	post	ant		li p.	uvea	igme	sphi	iris	iris	u.	al y r	1 1/16	dystropny –	hy –	0	oma	ge a glan	Z	rate	QI:	a: ec	er	m	9	ocor	nicro	
gene	nt hy	PV/I	큚	atio	tno	ıg/hı	lizec	capsular	nucleus	erior	rior	erio	erior		LENS	me	entai	ncte	пурс	colo	uveal cyst	IIVEA	keratitis.		-epi	CORNEA	/aty	d pr		lacri	distichiasis ectopic cilia	ectropion	entropion	EYELIDS	glaucoma	junc	GLOBE ophthal	
degeneration	/aloi	PHPV/PHTVL	VITREOUS	n/lu	tinh	yper	/cor	ular	eus	posterior sutures	anterior sutures	posterior cortex	anterior cortex		S	uveal melanoma	pigmentary uveitis	r dys	iris hypoplasia	iris coloboma	cyst	A S	itis/k	enac	theli	EA	pical	gland prolapse	NICTITANS	imal	ectopic cilia	nolo	ion	DS	ma	tivit	GLOBE microphthalmos	'
on	persistent hyaloid artery	7	Ö	subluxation/luxation	suspect not inherited	resorbing/hypermature	generalized/complete			ıres	res k	tex	ex		LENS TENS	ma	eitis	iris sphincter dysplasia	ia	a			pariitus pariitus	-endotnella	dystrophy—epithelial/stromal		plasmoma/atypical pannus	gland prolapse		imperforate lacrimal punctum						keratoconjunctivitis sicca	So	
	ery			ם	p	ıre	te							Punc.		מנז		ia				Pode	nath	d	rom		sun	Š		ctum						Са	LEF	(
				_										Incip.	3								2			1								1			LEFT EYE	
						Ш								Incomp.		] iris	to Ir	ris			□ n	nulti	iple		-		<u> </u>			Z		+	-1-			_		
	syne ant.	resis cham	ber							\			\	CATARACT	5535		to le		ea		□ s □ fi			ing	_			ì			()	SS						
								_		)			)	RAC		iris ler	she spi	ets gme	ent fo	oci/	no si	tran	ds					1		ノ	COKNEA	VIEV	Email:	Phone:	2	City:	0phth	0phth
									Р				-				doth							5			7	,						(V)	15	×	almolo	almolo
									T					Com													□ d	etach	ed			3	0	7	MAIN		Ophthalmologist Address:	Ophthalmologist Name:
														Comments													□ g	eogra	phic			9	2	655	4	5	dress:	me:
														ts													□ f	olds			RIG		S	1	E	. (	) F	1
														ĺ			_		0.00						_						RIGHTEYE	i   \	5)	E	1		Fin	1
	- 1		1				1							ļ .															П			1 1 1	~	1				- "
- 1																				01			2		10 C C C C C C C C C C C C C C C C C C C			u			YE		2	3		3	3 3	
															Z					OTHER			2		10 March 20		retin				YE FU	100	affer	739	)	St	200	)
															NOR					OTHER CO			2		10 March 20		retinal dy				YE FUND	100	ofera.	739 "	) ACVO#:	State:	TO SO	)
															NORMA					OTHER CONDIT			2		□ coloboma		retinal dyspla:				YE FUNDUS	Service Constitute	-	337 5	ACVO#:	State: OD	THE CON	) = +
														5a.*	NORMAL					OTHER CONDITION			2		10 March 20		retinal dysplasia		ret	70	YE FUNDUS	Service Constitute	-	345 JEE	) ACVO#: ] .	State: OA	JUNE CONT	、・・・ナー
														¥.	NORMAL		Unlisted conditions suspected	inherited. Describe in comments	Unlisted conditions suspected as	OTHER CONDITIONS	-	micropapilla	optic nerve hypoplasia	optic nerve coloboma	coloboma	choroidal hypoplasia	retinal dysplasia	retinopathy	retinal atrophy— generalized	retinal detachment	FUNDUS		offera. Com	045 182	1 - 1 - 1 - 1 - 1 - 1 - 1 - 1 - 1 - 1 -	State: OA Zip/po	THE CONTE	いったつ
															NORMAL			inherited. Describe in comments		OTHER CONDITIONS	-	micropapilla	optic nerve hypoplasia		10 March 20			retinopathy 🔲			FUNDUS		-	045 182	1 AVIO#: 1:1 95	State: OA Zip/spostal &	TO CONTHA	いたったい
															NORMAL		Unlisted conditions suspected	inherited. Describe in comments	Unlisted conditions suspected as	OTHER CONDITIONS	-	micropapilla	optic nerve hypoplasia	optic nerve coloboma	coloboma	choroidal hypoplasia		retinopathy 🔲 ds	retinal atrophy—	retinal detachment	FUNDUS L		-	045 18	11.54 III #000	State: OA Zip/postal &de: L	TO CONTHAT	いたっていた。
															NORMAL		Unlisted conditions suspected	inherited. Describe in comments	Unlisted conditions suspected as	OTHER CONDITIONS	-	micropapilla	optic nerve hypoplasia	optic nerve coloboma	coloboma	choroidal hypoplasia		retinopathy 🔲 ds	retinal atrophy—  generalized  aphic	retinal detachment	FUNDUS		-	240 186	11. St. 11. 11. 11. 11. 11. 11. 11. 11. 11. 1	State: OA Zip/postal @de:L)	CONTHAT	いたった

FEES AND CREDIT CARD INFORMATION ON THE BACK

Diplomate, American College of Veterinary Ophthalmologists

OF THE WHITE (OWNER) COPY

Owner's Copy

PennHIP Report
Referring Veterinarian: Dr Brad Hollstien

Clinic Name: Veterinary Medical Center Atascadero

Email:vmc1@att.net

Clinic Address:8165 Morro Rd suite A-E

Atascadero, CA 93422 Phone: (805) 461-3002

Fax:(805) 461-0163

Patient Information Client: WILLIAMS, CYNTHIA

Tattoo Num:

Patient Name: SHELBY

Patient ID:11029-9

Reg. Name: Shelby

Registration Num:

PennHIP Num:126639

Microchip Num:844867296

Species:Canine

Breed:LABRADOODLE

Date of Birth:21 Jan 2018

Age:13 months

Sex:Female

Weight:33.6 lbs/15.2 kgs

Date of Study:01 Feb 2019

Date Submitted:01 Feb 2019

Date of Report:05 Feb 2019

Findings Distraction Index (DI): Right DI = 0.43, Left DI = 0.41.

Osteoarthritis (OA): No radiographic evidence of OA for either hip.

Cavitation/Other Findings: No cavitation present.

Interpretation
Distraction Index (DI): The laxity ranking is based on the hip with the greater laxity (larger DI). In this case the DI used is

OA Risk Category: The DI is between 0.31 and 0.49. This patient is at mild risk for hip OA.

Distraction Index Chart:

### **LABRADOODLE**



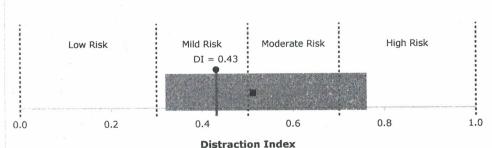

BREED STATISTICS: This interpretation is based on a cross-section of 6846 canine patients of the LABRADOODLE breed in the AIS PennHIP database. The gray strip represents the central 90% range of DIs (0.32 - 0.76) for the breed. The breed average DI is 0.51 (solid square). The patient DI is the solid circle (0.43).

SUMMARY: The degree of laxity (DI = 0.43) falls within the central 90% range of DIs for the breed. This amount of hip laxity places the hip at a mild risk to develop hip OA. No radiographic evidence of OA for either hip.



### **Canine Genetic Health Certificate™**

**Call Name:** 

Shelby

**Registered Name:** 

-

Australian Labradoodle

Breed: Sex: DOB:

Female

July 2017

Laboratory #:

128411

Registration #:

Δ

Microchip #:
Certificate Date:

AVID 844 867 296

Oct. 16, 2019

This canine's DNA showed the following genotype(s):

Gene	Genotype	Interpretation
SOD1	WT/WT	Normal (clear)
DNM1	WT/WT	Normal (clear)
SUV39H2	WT/WT	Normal (clear)
ATF2	WT/WT	Normal (clear)
RPGRIP1	WT/WT	Normal (clear)
PRCD	WT/WT	Normal (clear)
VWF	WT/WT	Normal (clear)
	SOD1 DNM1 SUV39H2 ATF2 RPGRIP1 PRCD	SOD1 WT/WT DNM1 WT/WT SUV39H2 WT/WT ATF2 WT/WT RPGRIP1 WT/WT PRCD WT/WT

WT, wild type (normal); M, mutant; Y, Y chromosome (male)

Helm Short

Helen F Smith, PhD

Assistant Laboratory Director

Egl Col

Casey R Carl, DVM Associate Medical Director

Paw Print Genetics® performed the tests listed on this dog. See the Laboratory Report for interpretation and recommendations based on these findings. The genes/diseases reported here were selected by the client. Normal results do not exclude inherited mutations not tested in these or other genes that may cause medical problems or may be passed on to offspring. These tests were developed and their performance determined by Paw Print Genetics. This laboratory has established and verified the tests' accuracy and precision. Because all tests performed are DNA-based, rare genomic variations may interfere with the performance of some tests producing false results. If you think these results are in error, please contact the laboratory immediately for further evaluation. In the event of a valid dispute of results claim, Paw Print Genetics will do its best to resolve such a claim to the customer's satisfaction. If no resolution is possible after investigation by Paw Print Genetics with the cooperation of the customer, the extent of the customer's sole remedy is a refund of the fee paid. In no event shall Paw Print Genetics be liable for indirect, consequential or incidental damages of any kind. Any claim must be asserted within 60 days of the report of the test results. Genetic counseling is available at Paw Print Genetics.

Office l	Use Only
APPL _	
RAD_	
CK	



Orthopedic Foundation for Animals 2300 E Nifong Blvd, Columbia, MO 65201-3806 Phone: (573) 442-0418; Fax: (573)875-5073 www.offa.org
A Not-For-Profit Organization

Office Use Only

### Application for Patellar Luxation Database

Sheet   Shee	or: DAKC CKC Other registry name:		1011016	ication	Appi				
Description of the control of the co	***************************************	Registration number: U AKC			Shelby	legistered nam			
Determinance of the proper frame.  Elizabeth Ferris  Commertance  Charling Milliams  Determinance  Charling Milliams  Determinance  Commertance  Com	30 17	7 30	F			treed: Lab			
Subject   State   St	ien crystal	Lil Joen	ip	•	): 🔲 Tattoo				
Light San Miguel  State CA 93451  San Miguel  State CA 93451	arian's name or veterinary hospital:	2   1   1		rris	lizabeth Fe	E			
San Miguel  State OA 93451  A+GSCADEN  Fhome:  D5-461-2689  Clickbeth ferris 100@gmail (805) Hel-3002  From 1 - 2689  Clickbeth ferris 100@gmail (805) Hel-3002  From 1 - 2689  Clickbeth ferris 100@gmail (805) Hel-3002  From 1 - 2689  Clickbeth ferris 100@gmail (805) Hel-3002  From 1 - 2689  Clickbeth ferris 100@gmail (805) Hel-3002  From 1 - 2689  Clickbeth ferris 100@gmail (805) Hel-3002  From 1 - 2689  From 1 - 2689  From 1 - 2689  From 1 - 2689  Click from 1 - 2689  From 1 - 2689  Authorization to Release Abnormal Results  I hereby authorize the OFA to release the results of its evaluation of the animal described on this application to the public if the results are abnormal from 1 - 2689  Click from 1 - 2689  Authorization to Release Abnormal Results  I hereby authorize the OFA to release the results of its evaluation of the animal described on this application to the public if the results are abnormal from 1 - 2689  Click from 1 - 2689  Click from 2 - 2689  Click from 3 - 2689  Click from 3 - 2689  Click from 4 - 2689	nay Medical Center	Veterinan	Cynthia Williams						
San MigNel Phone:    San MigNel	Morro Koad Suite A-D	8165 M	Tin (notice) and o	Way					
Reliabeth ferris 100 a gmail (805   46   -3002   MC 100 and the substitution of the animal described on this application. I understand that only narmal results will be released to the public unless the initials of an appear in the authorization box below which permits the 0FA to release abnormal stats to the public which permits the 0FA to release the results of its evaluation of the animal described on this application to the public if the results are abnormal results.  I hereby authorize the 0FA to release the results of its evaluation of the animal described on this application to the public if the results are abnormal results.  I hereby authorize the 0FA to release the results of its evaluation of the animal described on this application to the public if the results are abnormal results.  I hereby authorize the 0FA to release the results of its evaluation of the animal described on this application to the public if the results are abnormal results.  I hereby authorize the 0FA to release the results of its evaluation of the animal described on this application to the public if the results are abnormal results.  I hereby authorize the 0FA to release the results of its evaluation of the animal described on this application to the public if the results are abnormal results.  I hereby authorize the 0FA to release the results of its evaluation of the animal described on this application to the public if the results are abnormal results.  I hereby authorize the 0FA to release the results of its evaluation of the animal described on this application to the public if the results are abnormal results.  I hereby authorize the 0FA to release the results of its evaluation of the animal described on this application to the public if the results are abnormal results.  I hereby authorize the 0FA to release the results of its evaluation of the animal described on this application to the public if the results are abnormal results.  I hereby authorize the 0FA to release the results of its evaluation of the animal described on	E-mail:			State	liquel				
Authorization to Release Abnormal Results  I hereby authorize the OFA to release the results of its evaluation of the animal described on this application to the public if the results are abnormal rights of the public of the results of its evaluation of the animal described on this application to the public if the results are abnormal rights of the public of the results are abnormal rights.  I hormal  Authorization to Release Abnormal Results  I hereby authorize the OFA to release the results of its evaluation of the animal described on this application to the public if the results are abnormal rights.  I hormal  A classification of luxation  Grade 1—The patellae easily luxates manually at full extens tifle joint, but returns to the trochlea when released.  I luxated: I unilateral: I unilateral: I uxated: I unilateral: I uxated: I unitermittent I age of onset: I certify that the examination was performed according to the OFA procedure.  I DID verify tattoo my rochis on this dog  Veterinarian Signature  Specialty: I Practitioner, Specialist  Specialist  Specialist  Specialist  Specialist  Specialist  Specialist  Sinding was a group, owned/co-owned by Minimum of 5 individuals  Minimum of 5 individuals  Minimum of 5 individuals	161-3002 VMC1@aff.ne	gmail (805)461-	ferris100@	elizabeths	61-2689	805-4			
Patellar Examination Results   Second Patellar Examination Patellar Examination Results   Second Patellar Examination Pate	nal results will be released to the public unless the initials of a registered own	pupile.	autionitial tesures to the	nits the OFA to release a	thorization box below which bel	nnear in the a			
Classification of luxation   Grade 1—The patella easily luxates manually at full extensification   Grade 1—The patella easily luxates manually at full extensification   Grade 2—There is frequent patellar luxation which, in some becomes more or less permanent.   Grade 3—The patella is permanent and deviation of the tibial crest of between 30 degrees are from the cranial/caudal plane.   Grade 4—The tibia is medially twisted and the tibial crest further deviation medially with the result that it lies 50 degrees from the cranial/caudal plane.   Grade 4—The tibia is medially twisted and the tibial crest further deviation medially with the result that it lies 50 degrees from the cranial/caudal plane.   Grade 4—The tibia is medially twisted and the tibial crest further deviation medially with the result that it lies 50 degrees from the cranial/caudal plane.   Grade 4—The tibia is medially twisted and the tibial crest further deviation medially with the result that it lies 50 degrees from the cranial/caudal plane.   Grade 4—The tibia is medially twisted and the tibial crest further deviation medially with the result that it lies 50 degrees from the cranial/caudal plane.   Grade 4—The tibia is medially twisted and the tibial crest further deviation medially with the result that it lies 50 degrees from the cranial/caudal plane.   Grade 4—The tibia is medially twisted and the tibial crest further deviation medially with the result that it lies 50 degrees from the cranial/caudal plane.   Grade 4—The tibia is medially twisted and the tibial crest further deviation medially with the result that it lies 50 degrees from the cranial/caudal plane.   Grade 4—The tibia is medially twisted and the tibial crest further deviation medially with the result that it lies 50 degrees from the cranial/caudal plane.   Grade 4—The tibia is medially twisted and the tibial crest further deviation medially with the result that it lies 50 degrees from the cranial/caudal plane.   Grade 4—The tibia is medially twisted and the tibial crest further	ormal Results his application to the public if the results are abnormal	elease Abnorma imal described on this appl	ization to R	he results of its eve	thorize the OFA to release	l hereby au			
right  2. Patellar Luxation  bilateral  unilateral:   right   left   Grade 2—There is frequent patellar luxation which, in sor becomes more or less permanent.  luxated:   medial   lateral   Grade 3—The patella is permanently luxated with torsion and deviation of the tibial crest of between 30 degrees are from the cranial/caudal plane.  luxation is:   intermittent   permanent age of onset:   < 2 months   2-6 months   > 12 months   Grade 4—The tibia is medially twisted and the tibial crest further deviation medially with the result that it lies 50 dedegrees from the cranial/caudal plane.  licertify that the examination was performed according to the OFA procedure.  lipid by the first of				sults	Examination R	Patella			
bilateral unilateral:   right   left   becomes more or less permanent.   luxated:   medial   lateral   lateral   age of onset:   < 2 months   2-6 months   2-6 months   2-6 months   2-12 months   2-1	he patella easily luxates manually at full extension of the	☐ Grade 1—The pate	3		Veft	right			
luxated:   medial   lateral     Grade 3—The patella is permanently luxated with torsion and deviation of the tibial crest of between 30 degrees are from the cranial/caudal plane.    Grade 4—The tibia is medially twisted and the tibial crest further deviation medially with the result that it lies 50 degrees from the cranial/caudal plane.    Certify that the examination was performed according to the OFA procedure.   I certify that the examination was performed according to the OFA procedure.   I plD verify tattoo/microchip on this dog   I plD NOT verify	here is frequent patellar luxation which, in some cases	☐ Grade 2—There is	oft		eral	<b>J</b> bila			
Grade 4—The tibia is medially twisted and the tibial cress further deviation medially with the result that it lies 50 de degrees from the cranial/caudal plane.  I certify that the examination was performed according to the OFA procedure.  I pld verify tattoo/microchip on this dog  Veternarian Signature  Specialty: Practitioner, Specialist  Date  Fees Animals over 12 months	on of the tibial crest of between 30 degrees and 50 degr	and deviation of th	ateral permanent	ittent  p	ted: media	luxati			
Veternarian Signature  Specialty: Practitioner, Specialist  Date  Fees A litter of 3 or more submitted together	ation medially with the result that it lies 50 degrees to 9	further deviation n				age of			
Fees Animals over 12 months	hip on this dog	PFA procedure. ify tattoo/microchip on	ccording to the C	on this dog	erify tattoo/mikrochip	l certif			
A litter of 3 or more submitted together	Date	☐ Specialist	Practitioner,	Specialty:	rian Signature	Vetgin			
	rate: riduals submitted as a group, owned/co-owned by the same p mum of 5 individuals\$7.5	otal Individuals s	\$30.00 to	d together	itter of 3 or more submitte mals under 12 months of age	A Exams on an			
Mymens survey areas, mensy mensy areas	stercard, payable to the Orthopedic Foundation for Animals.	k), cash, Visa, or Mastercard	drawn on a U.S. bar	order (U.S. funds d					
Visa/Master Card Number Name on Card Exp Date CVV (sect	Exp Date CVV (security code)								

Office Use	Only
APPL	
RAD	
CK	



Orthopedic Foundation for Animals 2300 E Nifong Blvd, Columbia, MO 65201-3806 Phone: (573) 442-0418; Fax: (573)875-5073 www.offa.org A Not-For-Profit Organization

Office Use Only

Appli	cation 1	or Conge	enital Cardiac I	Jatabase	
Registered name: Shelby			Registration number: 🗆 AKC 🕒 CKC	Other registry name: Other registry #:	
Labradoodle	,	Sex:	Date of Birth (month-day-year): 1/3	0   17	
ID Number (if any): Tattoo	296	nip	Registration number of sire:	Registration numbe	Total dam:
ownername: Elizabeth Ferris	Cynthia	Williams	Veterhay Andia	Cete 2	1119
Mailing address: 2120 Presid	io Way		8165 Mario R	oad Suiter	4-D
San Migyel	State: CA	Zip/postal code: 93451	Atascader	E-mail:	93422
805-467-2689	E-mail: Clizabeth	erris 100@gr	mail (805) 46   -3007	2 VMC16	oatt, net
l hereby certify that the animal examined is the Signature of owner or authorized re	animal described on t	is application, I understain	nd that all normal results will be released to	the public.	
Authorization to Re	lease Abnorm	al Kesults	Authorization	n to Collect Statist	ical Data
☐ I hereby authorize the OFA to <b>rel</b> of the animal described on this a			I hereby authorize the examining the animal described on this agresults may be shared with the but will not be disclosed to the	oplication for <b>statistical pu</b> ACVIM or canine health res	poses. The
Point of maximal intensity:   Mitral valve area  Ac	Additional diagnosti or grade 2) murm loud heart murm exercise and revea a cardiac murmur urmur. astolic ortic or subaortic a cuspid valve area	c studies not indicated ur at rest. ur. led: continuous	Echocardiography if indicate  Echocardiography with Dolimits of normal.  Echocardiography with Dolequivocal: mild congenital nor excluded based on the Echocardiography with Dolimicative of congenital hemostribe any abnormal ech transvalvular or other pertine pulse/continuous wave  Summary evaluation and olequivocal cardiovascular examolequivocal cardiovascular examolequ	oppler was performed as all heart disease cannot be its study.  It is study.  It is performed a performed a peart disease.  It is cocardiographic or Dopent velocities in m/sec.  It left apical/subcospinion of the examine mination—congenital he examination—congenital status uncertain for breexamination indicative of examination indicative of the performance of the examination indicative of the	nd the results were be conclusively diagnose and the results were ppler findings, including tal r: art disease is not evident al heart disease cannot be ding.
I certify that the standards for car	this dog [	I DID NOT verify to	A were carefully followed in performattoo/microchip on this dog  Specialist,  Cardiologist	ming this examination. $oldsymbol{2}$	///19 Date
Fees Animals Over 12 Month Litter of 3 or more subr Exams on animals under 12 months of age	ns mitted together are considered prelin		Kennel Rate—Individuals subr Minimum of 5 individuals re not eligible for OFA numbers	\$7.5	0 per study
Payments can be made by check, mone	y order, (U.S. funds	drawn on a U.S. bank	cash, Visa, or Mastercard, payable to	o the Orthopedic Founda	tion for Animals.
Visa/Master Card Number		Name on Card	Ехр	Date	CVV (security code)